

## Cessation of Multiple Daily Insulin Injections in a Person with Twenty-Nine Years of “Type 1 Diabetes”

Joel LIM Guanyi<sup>1</sup>, Su Fen ANG<sup>1</sup>, Clara Tan SH<sup>1</sup>, Jessie Fong CW<sup>1</sup> and Su Chi LIM<sup>1,2\*</sup>

<sup>1</sup>Clinical Research Unit, Khoo Teck Puat Hospital, Singapore

<sup>2</sup>Diabetes Centre, Khoo Teck Puat Hospital, Singapore

### Abstract

Diabetes mellitus is a complex and etiologically heterogeneous metabolic disorder. Therefore, accurate classification of patients into diabetes-subtypes remains a challenge in clinical practice.

We report a 50-year-old, non-obese (Body Mass Index (BMI) 22.4 kg/m<sup>2</sup>) Chinese lady who was diagnosed with Type 1 Diabetes Mellitus (T1DM) at age 21. This diagnosis was made owing to abnormal glucose tolerance detected during pregnancy and the young-onset nature of the disease. Subsequently, a multiple daily insulin injection (MDI) regime was initiated and maintained for almost three decades. Given a few clinical features atypical of T1DM (i.e. relatively stable fasting and post-absorptive glucose profile along with being non-ketotic prone despite occasional interruption of MDI, suggesting preserved pancreatic  $\beta$  cell insulin secretory function), the diagnosis was re-visited. She was subjected to deep re-sequencing of a panel of 16 candidate genes implicated in monogenic diabetes (or Maturity Onset Diabetes of the Young [MODY]) using Next Generation Sequencing (NGS) technology. A glucokinase (GCK) coding non-synonymous mutation (S441W), novel among Asians was discovered. The mutation was predicted to be functionally deleterious by multiple bioinformatics algorithms. Additionally, one recent *in vitro* site-directed mutagenesis study reported reduced enzyme-substrate (i.e. glucose) affinity associated with this variant. This suggested a revised diagnosis of MODY2. Notwithstanding the long-standing duration of diabetes, she was successfully weaned off from all anti-diabetic agents over the next few months with modest impact on her global glycemic profile (HbA1c 6.4% to 6.9%).

Averting unnecessary long-term pharmacotherapy often means substantial health-cost savings, avoidance of potential treatment-related adverse-effects and importantly, better quality of life for the person and their family members. This case-report serves as an important reminder to reconsider the diagnosis and consider the option of genetic testing (especially in the era of NGS), among diabetic individuals with features atypical of the classic forms of diabetes.

**Keywords:** Maturity onset diabetes of the young (MODY); Misdiagnosis; Next-generation sequencing (NGS); Glucokinase (GCK) mutation

### Introduction

Diabetes is traditionally thought to be an etiologically-complex disorder stemming from the culmination of many factors including impaired insulin action and defect in pancreatic  $\beta$ -cell insulin secretion. Individualized therapeutics that effectively addresses the root cause is therefore challenging, and at times elusive. There is however, a subset of patients who suffer from diabetes resulting predominantly from a single gene mutation i.e. monogenic diabetes or traditionally called-maturity onset diabetes of the young (MODY). Each mutation has a high degree of penetrance, resulting in high blood glucose concentration characteristic of diabetes. While the genetic architecture of MODY continue to evolve, well established major candidate genes include Glucokinase (GCK), hepatic nuclear factor (HNF)1 $\alpha$ , HNF4 $\alpha$  and HNF1 $\beta$ , which collectively explain more than 90% of all MODY in most population [1]. Guided by precise molecular diagnosis, treatment targeting the root cause is likely to be more effective i.e. precision medicine. Unfortunately, such patients are often misdiagnosed as suffering from the more common T1DM (or young-onset type 2 diabetes (T2DM)) due to the young age of onset of the disease. Consequently, insulin treatment is often initiated and maintained indefinitely with unintended consequences.

### Case Report

A non-obese (with body mass index (BMI) 22.4 kg/m<sup>2</sup>) 50-year-old Chinese lady was diagnosed with Type 1 Diabetes Mellitus (T1DM) at age 21, owing to abnormal glucose tolerance detected during pregnancy. Subsequently, multiple daily insulin (MDI) injections of long-acting

insulin Detemir 10 u bed time and short-acting insulin Lispro 2 u TDS were given. This resulted in stable glycemic control (HbA1c hovering around the range of 6.4% to 7.2%) for close to three decades.

She was referred to a secondary care diabetes center for consideration of continuous subcutaneous insulin infusion (CSII) therapy with the aim of more consistently achieving a HbA1c target of  $\leq$ 6.5%. However, unlike individuals with longstanding T1DM (or T2DM), she had a very stable fasting and post-absorptive (pre-meal) glucose profile largely hovering around 5.0 mmol/L [2,3] (Table 1). Additionally, she was non-ketotic prone despite occasional interruption of MDI. These clinical features suggested preserved pancreatic  $\beta$ -cell insulin secretory function atypical of an individual with longstanding T1DM (or T2DM). Furthermore, she was tested negative for glutamic acid decarboxylase (GAD) antibody-a marker of T1DM associated  $\beta$ -cell autoimmunity, known to be fairly durable among Asians [4]. Therefore, the diagnosis of T1DM was re-visited.

The patient was enrolled in a monogenic diabetes pilot study [5].

**\*Corresponding author:** Su Chi LIM, Clinical Research Unit, Khoo Teck Puat Hospital, Singapore, Tel: +65-66022353; E-mail: [lim.su.chi@alexandrahealth.com.sg](mailto:lim.su.chi@alexandrahealth.com.sg)

**Received:** March 12, 2017; **Accepted:** March 27, 2017; **Published:** March 30, 2017

**Citation:** Joel LIM G, Su Fen ANG, Clara Tan SH, Jessie Fong CW, Su Chi LIM (2017) Cessation of Multiple Daily Insulin Injections in a Person with Twenty-Nine Years of “Type 1 Diabetes”. Diabetes Case Rep 2: 122. doi: [10.4172/2572-5629.1000122](https://doi.org/10.4172/2572-5629.1000122)

**Copyright:** © 2017 Joel LIM et al. This is an open-access article distributed under the terms of the Creative Commons Attribution License, which permits unrestricted use, distribution, and reproduction in any medium, provided the original author and source are credited.

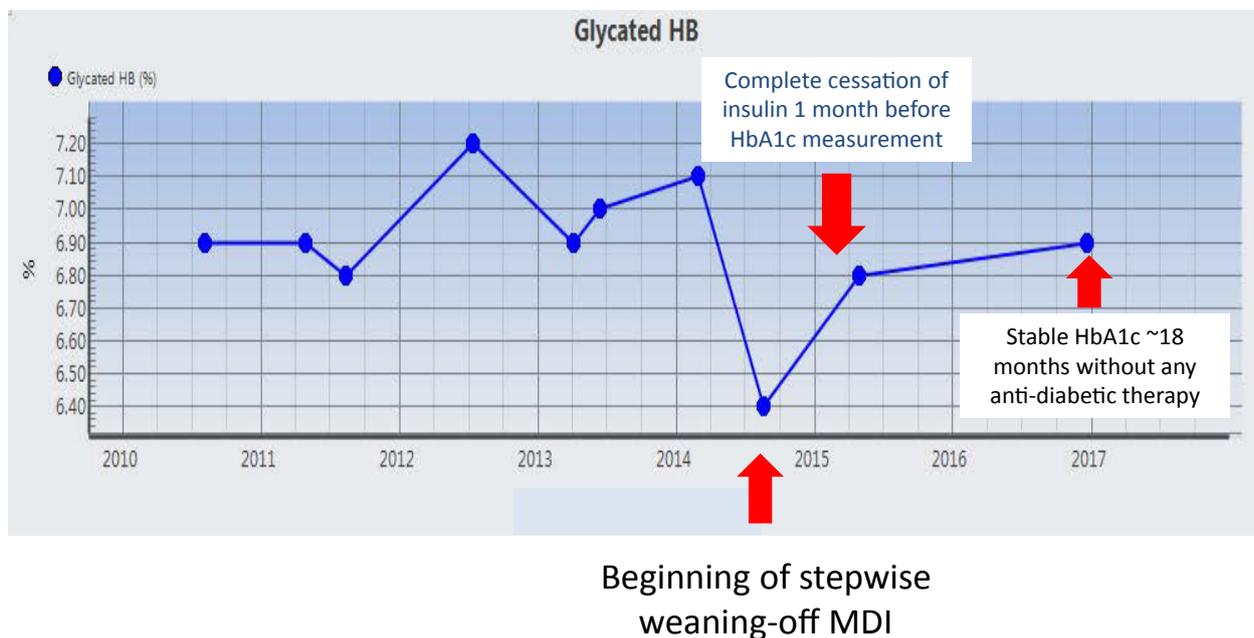

Figure 1: Serial HbA1c before and after stepwise weaning and eventual cessation of multiple daily insulin injections (MDI).

Breakfast		Lunch		Dinner	
Pre	Post	Pre	Post	Pre	Post
5.1	7.7	5.2	8.0	4.9	6.9
5.0	8.1	4.8	7.4	5.1	8.3
4.9	7.9	5.6	8.2	5.5	7.5
5.2	8.2	5.4	9.9	5.3	8.4
5.1	7.8	5.5	8.8	5.2	9.3

Table 1: Self glucose monitoring results showing very stable fasting and post-absorptive (pre-meal) blood glucose (in mmol/L) profile, consistent with preserved pancreatic  $\beta$ -cell insulin secretory function, which is atypical of an individual with longstanding "Type 1 Diabetes".

A panel of 16 candidate genes commonly implicated in monogenic diabetes were deep re-sequenced using Ion Torrent PGMTM (Life Technologies) with an average read-depth of 100 times. These 16 candidate genes include 13 known MODY genes (*GCK*, *HNF1A*, *HNF4A*, *HNF1B*, *NEUROD1*, *INS*, *CEL*, *PDX1*, *PAX4*, *BLK*, *KLF11*, *KCNJ11* and *ABCC8*), one insulin resistance gene (*INSR*) and two lipodystrophy associated diabetes genes (*LMNA* and *PPARG*). A *GCK* coding non-synonymous mutation (S441W), novel in Asian populations, was discovered and subsequently confirmed by bi-directional Sanger capillary sequencing technology. The mutation was predicted to be functionally deleterious by open-resource bioinformatics tools SIFT and PolyPhen-2. The *GCK* gene codes for glucokinase which phosphorylates glucose to glucose 6-phosphate. This takes place in the first step of the glycolysis pathway, metabolizing glucose to release its stored energy. By means of this reaction, glucokinase functions as the glucose sensor of pancreatic  $\beta$ -cells [6]. The missense mutation, substituting tryptophan for serine at position 441, decreases the glucose affinity of glucokinase [7], thereby leading to a right-shift in the  $\beta$ -cell glucose-sensitivity. Therefore, glucose homeostatic mechanisms are still functional albeit at a mildly elevated glucose set-point. Hence, the patient was re-diagnosed as having MODY2 and was advised to wean off insulin replacement therapy.

To ensure safety, a stepwise insulin reduction algorithm was

adopted. Therefore, the prandial ultra-rapid action insulin-Lispro was first omitted for breakfast. When glucose monitoring suggested blood glucose profile to be no different from previous values after 3 days, insulin-Lispro was then omitted for lunch. Likewise, prandial insulin at dinner was omitted 3 days later. Patient's preference was to be kept on bedtime Detemir 10 u for a few more weeks to ensure no ketosis. Subsequently, Detemir was stepwise-reduced by 2 units every week till total daily dose of 4 units, which was stopped when fasting glucose remained stable. Hence, despite almost 3 decades of MDI treatment, she was completely taken off insulin successfully (Figure 1).

## Discussion

There are several clinical lessons to be gleaned from this case-report.

Firstly, awareness of the etiological heterogeneity of diabetes mellitus needs greater highlight among clinicians. Notwithstanding its high prevalence, diabetes remains a challenge which defies accurate classification. In the clinics, it is not uncommon to meet patients with features atypical of the classic forms of type 1 or 2 diabetes [8]. Therefore, high degree of awareness of less common diabetes-subtype, assisted by web-based open-resources such as the "MODY-calculator" may help identify individuals eligible for genetic testing [9]. High-throughput NGS may potentially revolutionize the diagnostic algorithm of diabetes thereby ushering in the era of pharmacogenetics i.e. precision medicine for diabetes [10,11].

Secondly, the present recommendation to actively screen for gestational diabetes (GDM) with a set of strict blood glucose criteria among expecting women can be exploited to facilitate the case-finding for MODY2 [12]. Therefore, expecting women with glucose intolerance harboring clinical features atypical of GDM (e.g. slim individual, as in our case-report) may warrant consideration of other form of diabetes such as MODY2. Given the potential implication of fetal growth and glycemic management during pregnancy in the setting of maternal-fetal discordance in *GCK* mutation status, confirming the diagnosis of

MODY2 is not just an academic exercise [13]. Hence, stake-holders in the field of GDM may wish to incorporate case-finding for MODY2 in the overall diagnostic workup.

Thirdly, careful consideration should be made to modify treatment (in this case, gradual cessation of insulin) informed by the genetic diagnosis (i.e. MODY2). It has been reported that MODY2 requires no specific pharmaco-therapeutics. Importantly, the omission of anti-diabetic treatment does not lead to vascular complications among these subjects despite a median duration of 48.6 years of hyperglycemia [14,15]. Therefore, the most appropriate treatment based on accurate diagnosis often means substantial health-cost savings, avoidance of potential treatment-related adverse-effects and importantly, better quality of life for the person and their family members [16].

#### Acknowledgement

We would like to thank the patient for her participation and members of the KTPH Diabetes Centre for their support. This study is funded by National Healthcare Group (NHG)-Khoo Teck Puat Hospital (KTPH) Small Innovative Grants: SIGI/13038 and SIGII/14001.

#### References

1. Gardner DS, Tai ES (2012) Clinical features and treatment of maturity onset diabetes of the young (MODY). *Diabetes Metab Syndr Obes* 5: 101-108.
2. Bode BW, Schwartz S, Stubbs HA, Block JE (2005) Glycemic characteristics in continuously monitored patients with type 1 and type 2 diabetes: Normative values. *Diabetes Care* 28: 2361-2366.
3. Ollerton RL, Playle R, Ahmed K, Dunstan FD, Luzio SD, et al. (1999) Day-to-day variability of fasting plasma glucose in newly diagnosed type 2 diabetic subjects. *Diabetes Care* 22: 394-398.
4. Tan HH, Lim SC (2001) Latent autoimmune diabetes in adults (LADA): A case series Singapore. *Med J* 42: 513-516.
5. Ang SF, Lim SC, Tan C, Fong JC, Kon WY, et al. (2016) A preliminary study to evaluate the strategy of combining clinical criteria and next generation sequencing (NGS) for the identification of monogenic diabetes among multi-ethnic Asians. *Diabetes Res Clin Pract* 119: 13-22.
6. Fajans SS, Bell GI, Polonsky KS (2001) Molecular mechanisms and clinical pathophysiology of maturity-onset diabetes of the young. *N Engl J Med* 345: 971-980.
7. Barbetti F, Cobo-Vuilleumier N, Dionisi-Vici C, Toni S, Ciampalini P, et al. (2009) Opposite clinical phenotypes of glucokinase disease: Description of a novel activating mutation and contiguous inactivating mutations in human glucokinase (GCK) gene. *Mol Endocrinol* 23: 1983-1989.
8. McCarthy MI, Hattersley AT (2008) Learning from molecular genetics: Novel insights arising from the definition of genes for monogenic and type 2 diabetes. *Diabetes* 57: 2889-2898.
9. Shields BM, McDonald TJ, Ellard S, Campbell MJ, Hyde C, et al. (2012) The development and validation of a clinical prediction model to determine the probability of MODY in patients with young-onset diabetes. *Diabetologia* 55: 1265-1272.
10. Patel KA, Oram RA, Flanagan SE, De Franco E, Colclough K, et al. (2016) Type 1 diabetes genetic risk score: A novel tool to discriminate monogenic and type 1 diabetes. *Diabetes* 65: 2094-2099.
11. McCarthy MI (2015) Genomic medicine at the heart of diabetes management. *Diabetologia* 58: 1725-1729.
12. Kalter-Leibovici O, Freedman LS, Olmer L, Liebermann N, Heymann A, et al. (2012) Screening and diagnosis of gestational diabetes mellitus: Critical appraisal of the new international association of diabetes in pregnancy study group recommendations on a national level. *Diabetes Care* 35: 1894-1896.
13. Chakera AJ, Carleton VL, Ellard S, Wong J, Yue DK, et al. (2012) Antenatal diagnosis of fetal genotype determines if maternal hyperglycemia due to a glucokinase mutation requires treatment. *Diabetes Care* 35: 1832-1834.
14. Steele AM, Shields BM, Wensley KJ, Colclough K, Ellard S, et al. (2014) Prevalence of vascular complications among patients with glucokinase mutations and prolonged, mild hyperglycemia. *JAMA* 311: 279-286.
15. Chakera AJ, Steele AM, Gloyn AL, Shepherd MH, Shields B, et al. (2015) Recognition and management of individuals with hyperglycemia because of a heterozygous glucokinase mutation. *Diabetes Care* 38: 1383-1392.
16. Naylor RN, John PM, Winn AN, Carmody D, Greeley SA, et al. (2014) Cost-effectiveness of MODY genetic testing: Translating genomic advances into practical health applications. *Diabetes Care* 37: 202-219.

**Citation:** Joel LIM G, Su Fen ANG, Clara Tan SH, Jessie Fong CW, Su Chi LIM (2017) Cessation of Multiple Daily Insulin Injections in a Person with Twenty-Nine Years of "Type 1 Diabetes". *Diabetes Case Rep* 2: 122. doi: [10.4172/2572-5629.1000122](https://doi.org/10.4172/2572-5629.1000122)

#### OMICS International: Open Access Publication Benefits & Features

##### Unique features:

- Increased global visibility of articles through worldwide distribution and indexing
- Showcasing recent research output in a timely and updated manner
- Special issues on the current trends of scientific research

##### Special features:

- 700+ Open Access Journals
- 50,000+ editorial team
- Rapid review process
- Quality and quick editorial, review and publication processing
- Indexing at major indexing services
- Sharing Option: Social Networking Enabled
- Authors, Reviewers and Editors rewarded with online Scientific Credits
- Better discount for your subsequent articles

Submit your manuscript at: <http://www.omicsonline.org/submission/>